Bardet-Biedl Syndrome with Bronchiectasis: A Rare Association

Dhrubajyoti Bandyopadhyay¹, Ritesh Chakraborty², Sabyasachi Mukhopadhyay³, Manoj Mahata⁴, Adrija Hajra⁵

¹Senior Resident, Department Of Accident And Emergency, Lady Hardinge Medical College, New Delhi.

²Post Graduate Trainee, Department Of Internal Medicine, RG Kar Medical College, Kolkata
³RMO, Department Of Internal Medicine, NBMC
⁴Senior Resident, Department Of Internal Medicine, RG Kar Medical College, Kolkata

⁵Post graduate trainee, department of Internal MedicineIPGMER

Abstract: We are presenting a 16-year-old boy who presented with recurrent respiratory tract infection since childhood with hypogonadism, obesity, dimness of vision and delayed developmental milestones. On further examination, he was found to be a case of Bardet-Biedl syndrome (BBS), a rare genetic disorder with varied presentation associated with bronchiectasis. BBS is diagnosed mainly based on the clinical features developed over time. To the best of our knowledge this is the second case of BBS associated with bronchiectasis.

I. Introducton

Bardet-Biedl syndrome (BBS) is arare autosomal recessive pleiotropic phenotype genetic disorder. Diagnosis is mainly based on the clinical features. Currently 19 genes are known to be associated with 80% of BBS.[1]The disease frequency is estimated to be 1 per 1,60,000 population in Northern European population and in Arabian population it is estimated to be 1 in 13 500 population due to higher rate of consanguineous marriage.[2] This syndrome was name after Dr Georges Bardet and Arthur Biedl who described first case in the year 1920.[3] BBS is considered to be a ciliary defect where immotile cilia is affected more. Defective immotile cilia is responsible for cystic kidney, retinitis pigmentosa, anosmia, hearing loss, polydactyly and situs inversus.[3] Though murine model in BBS had suggested respiratory involvement but bronchiectasis report is extremely rare in human.[4]

II. Case presentation

A 16-year-old Muslim male from West Bengal, India presented with two years history of recurrent productive cough and respiratory distress which was aggravated for last two weeks. He had also history of occasional hemoptysis and fever. He had had history of intermittent oral antibiotic treatment due to lung infection. His mother also complained of delayed developmental milestones including motor, language, and psycho-social milestones. Due to poor performance in the school he was dropped out from the first standard. He had no interest in games, toys and peer group. He only could manage household works. His perinatal period was uneventful and was born vaginally without any complication. He had a history of repeated infection since childhood and was treated with antibiotics. From the three years of age he had visual disturbance which was gradually progressive. His other two siblings were healthy. There was no history of consanguineous marriage of his parents. History of early morning penile tumescence and ejaculation were absent. On examination, he was obese (Body mass index- 31.2 kg/m²; height-143cm, weight-64 kg) with no facial and axillary hair and female type distribution of pubic hair. He had mild pallor, bilateral gynaecomastia and postaxial polydactyly of all four limbs [FIGURE-1]. Blood pressure was 110/80 mm of Hg and pulse was 88/min regular. Respiratory rate was 26/min and temperature was102°F On chest auscultation, there was coarse biphasic crepitation in right upper and mid zone with bronchial breath sound with normal vesicular sound on left side. Genital examination revealed small size penis and testicles. [FIGURE-2] Central nervous system examination showed subnormal intelligent quotient (IQ) (IQ-42) and vision was limited to perception of hands movement only though the pupillary light reflex was preserved.

III. Investigations

Ophthalmoscopic Examination: he had waxy disc pallor with bony spicules like structures on both fundus and bilateral peripheral attenuation of retinal vessels consistent with the diagnosis of retinitis pigmentosa. **[FIGURE-3]**

Laboratory Investigations: Apart from mild pallor all other laboratory reports including oral glucose tolerance tests, liver function tests, renal function tests, thyroid function tests, lipid profile, urine analysis, ultrasonography of abdomen, electrocardiography and echocardiography were normal. Sputum for acid fast bacilli and culture was negative. Chest X-ray and contrast enhanced computed tomography of chest showed consolidation with bronchiectasis noted at right upper lobe, middle lobe and superior segment of right lower lobe. [**FIGURE 4 AND 5**]. On ultrasonography (USG) of scrotal sac right and left testis were $3 \times 1.7 \times 1.3$ cm and $3 \times 2.1 \times 1.6$ cm respectively. USG abdomen and MRI brain was normal. After analysing the clinical features and laboratory investigations we diagnosed him as a case of BBS with right lung bronchiectasis.

IV. Differential Diagnosis

Alström syndrome Meckel syndrome McKusick-Kaufman syndrome (MKKS) Biemond II syndrome Prader-Willi syndrome Cohen syndrome Hurler's syndrome

V. Treatment

He was admitted and moist oxygen inhalation with bronchodilator therapy (salbutamol and Ipratropium) were started. Intravenous piperacillin and tazobactum (4.5gm thrice daily) with oral azithromycin (500mg once daily) were administered for 10 days. After 10 days of hospitalization patient was discharged with the advice of influenza and pneumococcal vaccination, to maintain adequate hydration, testosterone supplementation, low calorie diet, regular physiotherapy and exercise and ophthalmology follow-up.

VI. Discussion

Modified diagnostic criteria for BBS based on a study conducted in England on 109 BBS patients requires four primary features or three primary plus two secondary features.[**Table 1**] [5]Due to rarity of disease and varied presentation this disease is typically missed until late adolescent and even upto adulthood. [2]The full spectrum of BBS is found only in 40-45% of cases. [6]

The most common mutation responsible for BBS involves BBS1(located on chromosome 11q13) and BBS10(located on chromosome 12q21.2) genes accounting for 23.2% and 20% of cases respectively.[2]Chromosome 3 mutation is responsible for polydactyly and chromosome 15 mutation is associated with morbid obesity. BBS protein encoded by BBS gene are found in basal body and cilia of cells. BBS protein forms 'BBSome' which is responsible for trafficking of vesicles to the base of cilia with the help of GDP/GTP exchange factor Rab8and thus maintaining ciliary function. It is also called as intraflagellar transport (IFT). [7] [8] Abnormality in the ciliary function due to BBS gene defect is the main causative factor for developing variety of phenotypic manifestations. Defect in the IFT of retinal cilia is responsible for death of photoreceptor cells leading to retinal dystrophy. [9] Disruption of Wntand hedgehog signaling pathways are responsible for obesity and limb malformations respectively.[10, 11] There is also evidence of peripheral leptin resistance which leads to adiposity. [12]Total genetic mutation load across all BBS genes and environmental interaction influence the expressivity of varied disease symptoms. Chromosome and ciliary structure analysis couldn't be performed in our case. Though the motile cilia is relatively spared in BBS, increased prevalence of respiratory distress syndrome(RDS) (12%), otitis media (33%), rhinitis (36%) and asthma(21%) have been reported.[4] But the incidence of these disorders in BBS are far less than in primary ciliary dyskinesia(PCD) which specifically involves motile cilia. PCD associated with retinitis pigmentosa and bronchiectasis is not so scarce.[13, 14] But bronchiectasis associated with BBS is extremely rare. To the best of our knowledge only one case of BBS with bronchiectasis had been reported so far in literature. [15]

There is currently no known curative specific therapy except managing complications. In this case bronchiectasis was managed with antibiotics and maintenance of bronchial hygiene.

VII. Conclusion

BBS presents with multitude of symptoms. Symptoms may develop simultaneously or develop over time. To diagnose early, respiratory symptoms in patients with diminished vision or hypogonadism should raise the suspicion of BBS associated with bronchiectasis. Bronchiectasis needs to be managed with maintenance of bronchial hygiene, antibiotics and bronchodilator therapy.

References

- Khan SA, Muhammad N, Khan MA, Kamal A, Rehman ZU, Khan S. Genetics of Human Bardet-Biedl Syndrome, an Updates. Clin Genet. 2016 Jan 14. doi: 10.1111/cge.12737
- [2]. Forsythe E, Beales PL. Bardet–Biedl syndrome.European Journal of Human Genetics (2013) 21, 8–13; doi:10.1038/ejhg.2012.115; published online 20 June 2012
- [3]. Bardet Biedl Syndrome. National Organization for Rare Disorders (NORD). http://rarediseases.org/rare-diseases/bardet-biedlsyndrome/
- [4]. Shoemark A, Dixon M, Beales PL, Hogg CL. Bardet Biedl syndrome: motile ciliary phenotype. Chest. 2015 Mar; 147(3):764-70. doi: 10.1378/chest.13-2913.
- [5]. P L Bealesa, N Elcioglub, A S Woolfc, D Parkerd, F A Flintera. New criteria for improved diagnosis of Bardet-Biedl syndrome: results of a population survey.J Med Genet 1999;36:437-446 doi:10.1136/jmg.36.6.437
- [6]. Prosperi L, Cordella M, Bernasconi S. Electroretinography and diagnosis of theLaurence-Moon-Bardet-Biedl syndrome in childhood. J Pediatr Ophthalmol 1977; 14:305–8.
- [7]. Ansley SJ, Badano JL, Blacque OE, Hill J, Hoskins BE, Leitch CC, Kim JC, Ross AJ, Eichers ER, Teslovich TM, Mah AK, Johnsen RC, Cavender JC, Lewis RA, Leroux MR, Beales PL, Katsanis N (October 2003). "Basal body dysfunction is a likely cause of pleiotropic Bardet–Biedl syndrome". Nature 425 (6958): 628–33. doi: 10.1038/nature02030.
- [8]. Blacque OE, Reardon MJ, Li C, McCarthy J, Mahjoub MR, Ansley SJ, Badano JL, Mah AK, Beales PL, Davidson WS, Johnsen RC, Audeh M, Plasterk RH, Baillie DL, Katsanis N, Quarmby LM, Wicks SR, Leroux MR. (2004). "Loss of C. elegans BBS-7 and BBS-8 protein function results in cilia defects and compromised intraflagellar transport". Genes Dev. 18 (13): 1630–42. doi:10.1101/gad.1194004. PMC 443524.
- [9]. Sedmak T, Wolfrum U (April 2010). "Intraflagellar transport molecules in ciliary and nonciliary cells of the retina". J. Cell Biol. 189 (1): 171–86. doi:10.1083/jcb.200911095.
- [10]. Marion V, Stoetzel C, Schlicht D,Messaddeq N, Koch M, Flori E et al. Transient ciliogenesis involving Bardet-Biedl syndrome proteins is a fundamental characteristic of adipogenic differentiation. Proc Natl AcadSci USA 2009; 106: 1820–1825.
- [11]. Mockel A, Perdomo Y, Stutzmann F, Letsch J, Marion V, Dollfus H: Retinal dystrophy in Bardet-Biedl syndrome and related syndromic ciliopathies. ProgRetin Eye Res 2011; 30: 258–274.
- [12]. Sheffield VC: The blind leading the obese: the molecular pathophysiology of a human obesity syndrome. Trans Am Clin ClimatolAssoc 2010; 121: 172–181.
- [13]. De Brauwer PJ, Blaise P, Hermans G, Boniver V, Bartsch P, Rakic JM. Retinitis. pigmentosa and bronchiectasis: A case report on rare association suggestive of common underlying primary ciliary dyskinesia. Bull SocBelgeOphtalmol 2010; 314:9-14.
- [14]. Iannaccone A, Breuer DK, Wang XF, Kuo SF, Normando EM, Filippova E, et al. Clinical and immunohistochemical evidence for an X-linked retinitis pigmentosa syndrome with recurrent infections and hearing loss in association with an RPGR mutation. J Med Genet 2003; 40:e118.
- [15]. Gothi D, Kadam M. Bardet Biedle Syndrome with Bronchiectasis. Pulmon, Jan-Apr 2012; 14(1):31-34.

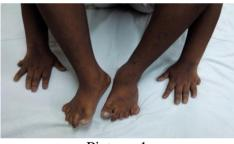

Picture. 1

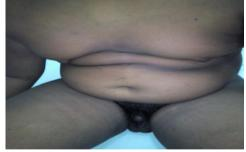

Picture. 2

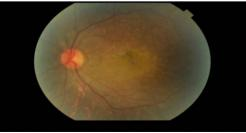



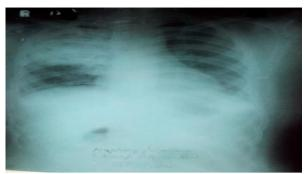

Picture. 4

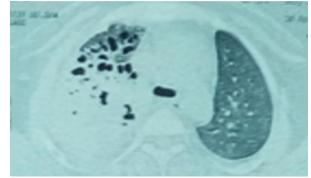

Picture. 5

Primary Features Frequency Of In Our Patient		
11 mary 1 catures	Association	
Rod-Cone	>90%	Present
Dystrophy		
Male Hypogonadotropic	88%	Present
Hypogonadism		
Obesity	72%-96%	Present
Postaxial Polydactyly	21%-69%	Present
Learning Disabilities	62%	Present
Renal Anomalies	53-82%	Not Present
Secondary Features		
Speech Disorder/Delay	47%	Present
Strabismus/Cataracts/Astigmatism		
Brachydactyly/Syndactyly		
Developmental Delay	50%	Present
Polyuria/Polydipsia (Nephrogenic	33%	Not Present
Diabetes Insipidus)		
Ataxia/Poor	40%	Not Present
Coordination/Imbalance		
Mild Spasticity (Especially Lower		Not Present
Limbs)		
Diabetes Mellitus	45%	Not Present
Dental Crowding/	27%	Not Present
Hypodontia/Small Roots/High		
Arched Palate		
Left Ventricular	7%	Not Present
Hypertrophy/Congenital Heart		
Disease		
Hepatic Fibrosis		Not Present

Table-1- Diagnostic Criteria Which Are Present In Our Patient